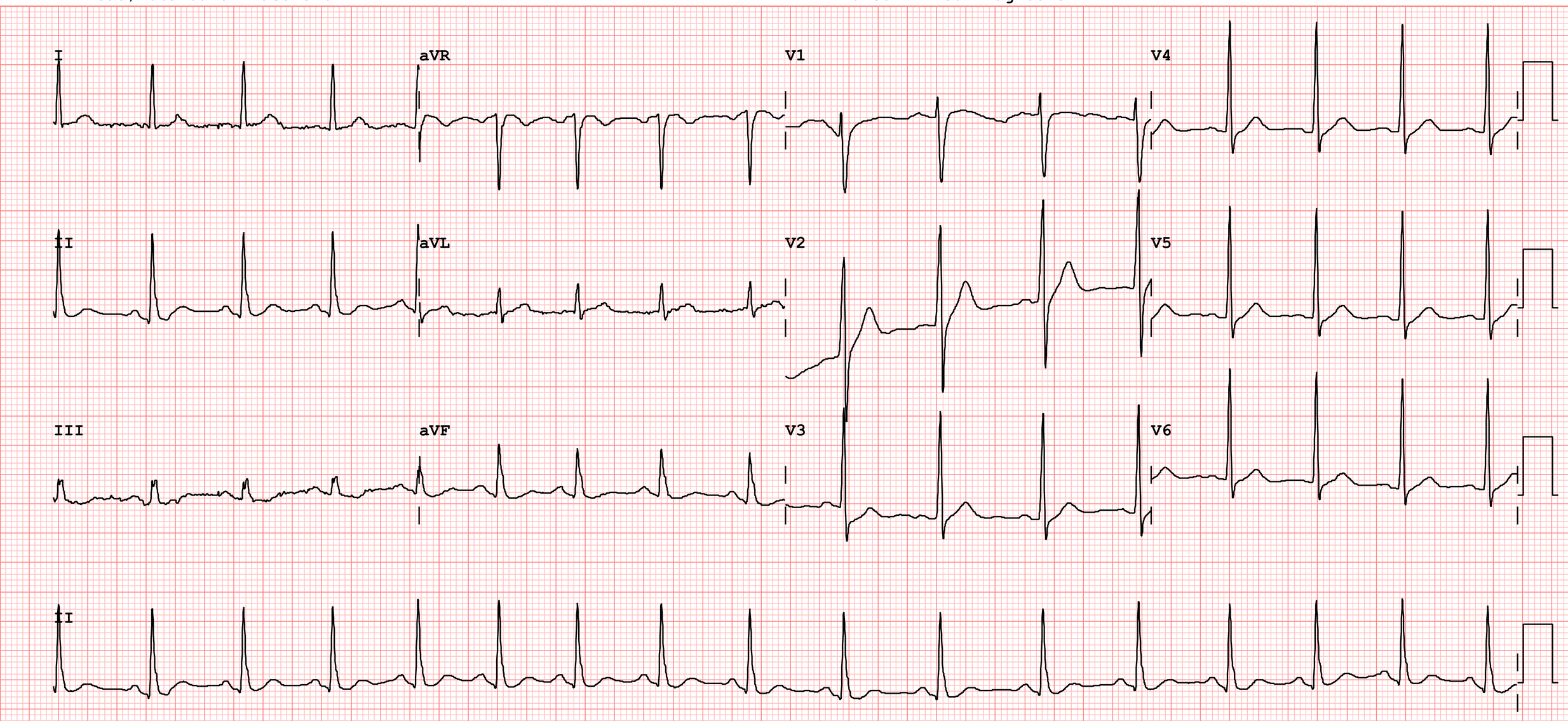
MD AFROZ 01/10/2024 10:30:28

31 Years Male SRINIVASA HEART CENTRE,HNK,WGL.

Rate	99	. SINUS RHYTHM	normal P axis, V-rate 50- 99
RR	606	. CONSIDER RIGHT ATRIAL ENLARGEMENT	P >0.24mV limb lead
PR	149	. MINIMAL ST DEPRESSION, INFERIOR LEADS	ST <-0.04mV, II III aVF
QRSD	87	. BORDERLINE ST ELEVATION, ANTERIOR LEADS	ST >0.15mV in V1-V4
QT	308	. BASELINE WANDER IN LEAD(S) V1,V2,V3,V4,V5,V6	
QTcB	396		
QTcF	364		
--AXIS--			
P	75		
QRS	50		
T	2		

- BORDERLINE ECG -

12 Lead; Standard Placement Unconfirmed Diagnosis



Device: Speed: 25 mm/sec Limb: 10 mm/mV Chest: 10.0 mm/mV F 60~ 0.15-150 Hz 100B CL P?